

APPROVED	O G. FIG. No	rel
BY	CLASS	SUBCLASS
DRAFTSMAN	514	2

6511958

Radial Tear

FIG. 1A

Suture Repair + Resection

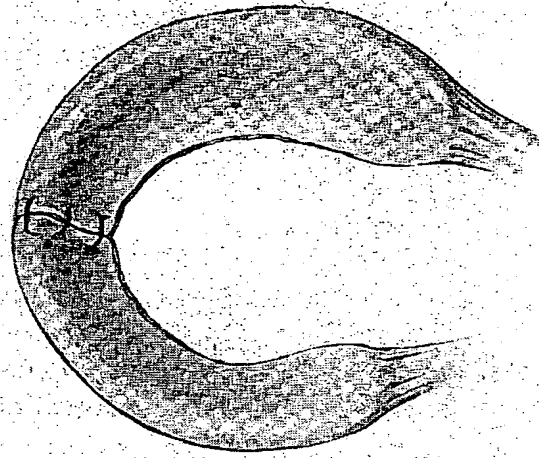

FIG. 1B

Triple Bucket Handle Tear

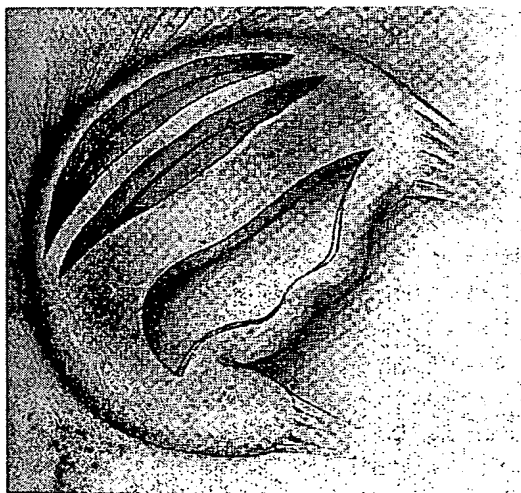

FIG. 1C

Suture Repair and Resection

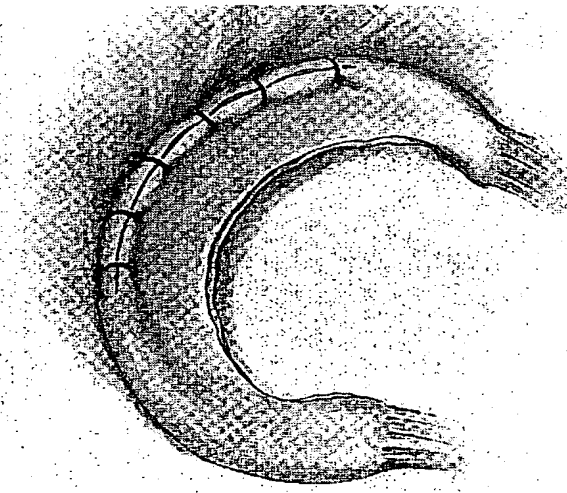

FIG. 1D

Sup 17

APPROVED	O G. FIG. None	
BY	CLASS	SUBCLASS
DRAFTSMAN	514	2

FIG. 2B



CMI-II Meniscus

FIG. 2A

APPROVED	O.G. FIG. None	
BY	CLASS	SUBCLASS
DRAFTSMAN	514	2



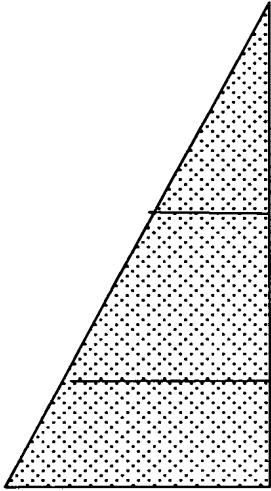

Zone: 1 2 3

- Zone 1: Outer, vascularized zone- "repairable"
- Zone 2: Middle, semi- vascularized- "irrepairable"
- Zone 3: Inner, avascular zone- "irrepairable"

FIG. 3A



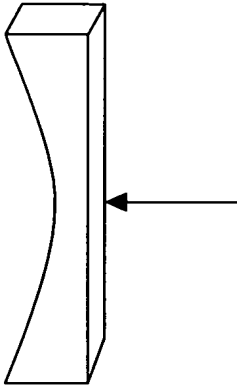

Collagen
Thickness
1-3 mm

FIG. 3B

APPROVED	O G. FIG. None	
BY	CLASS	SUBCLASS
DRAFTSMAN	54	2



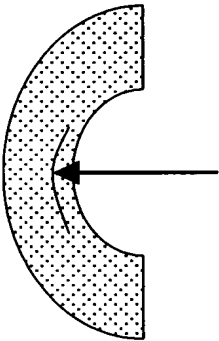

Longitudinal Tear in Avascular Area

FIG. 4A

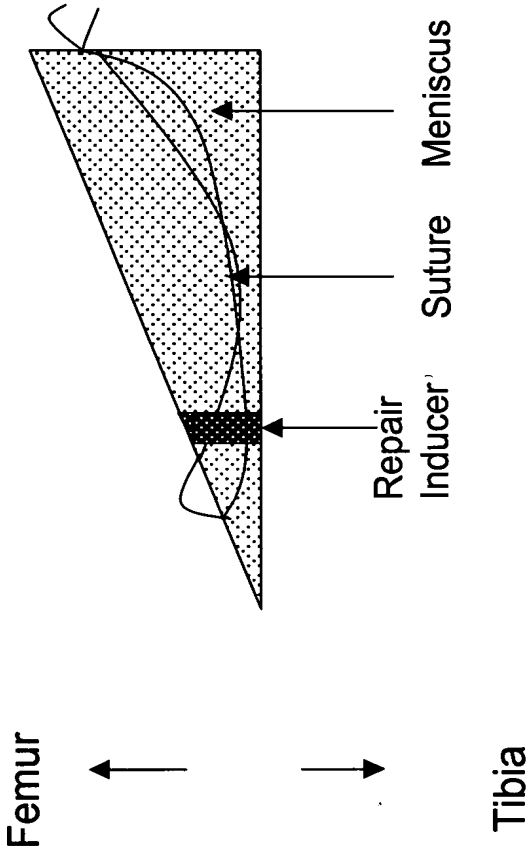

FIG. 4B

APPROVED	O.G. FIG. <i>None</i>	
BY	CLASS	SUBCLASS
DRAFTSMAN	514	2

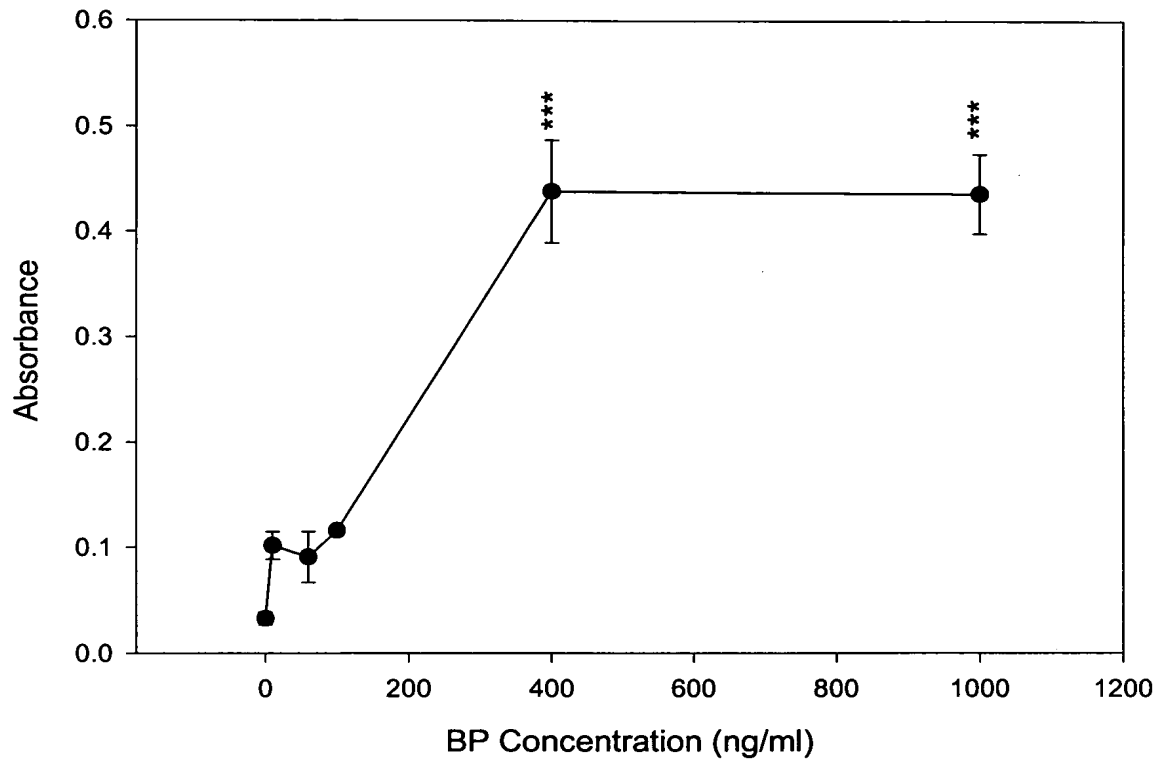

FIG. 5

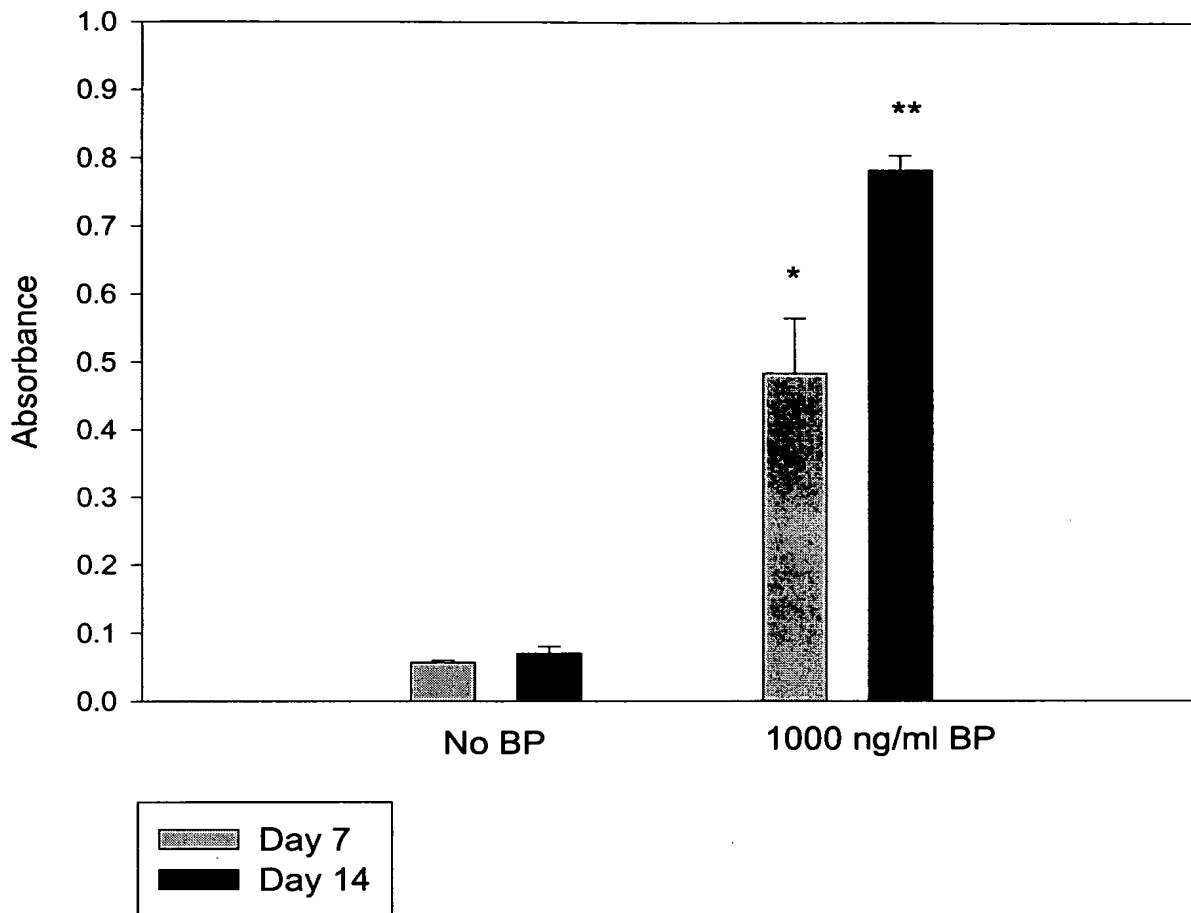

FIG. 6

APPROVED	O G. FIG. <i>None</i>	
BY	CLASS	SUBCLASS
DRAFTSMAN	514	2

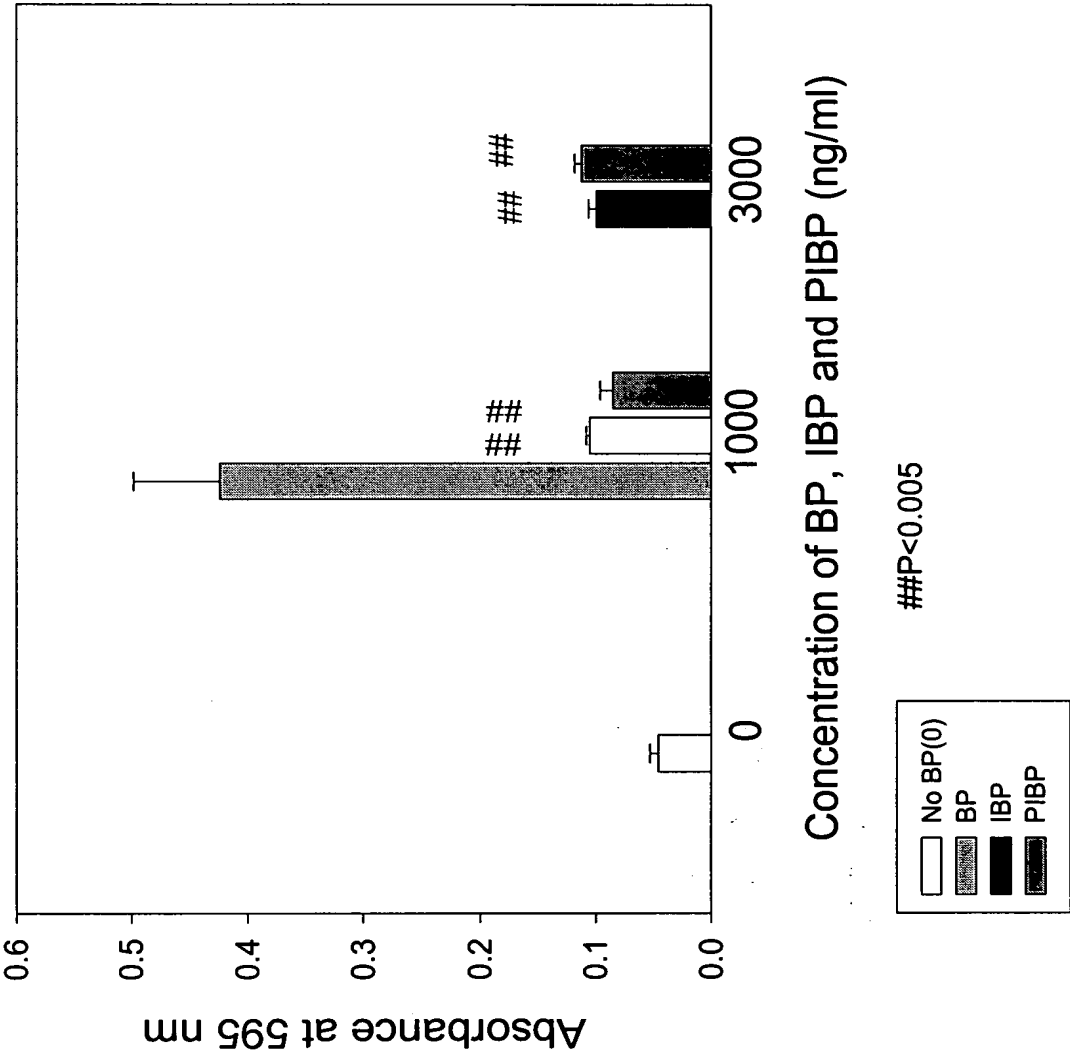

FIG. 7

APPROVED	O G. FIG. <i>None</i>	
BY	CLASS	SUBCLASS
DRAFTSMAN	514	2

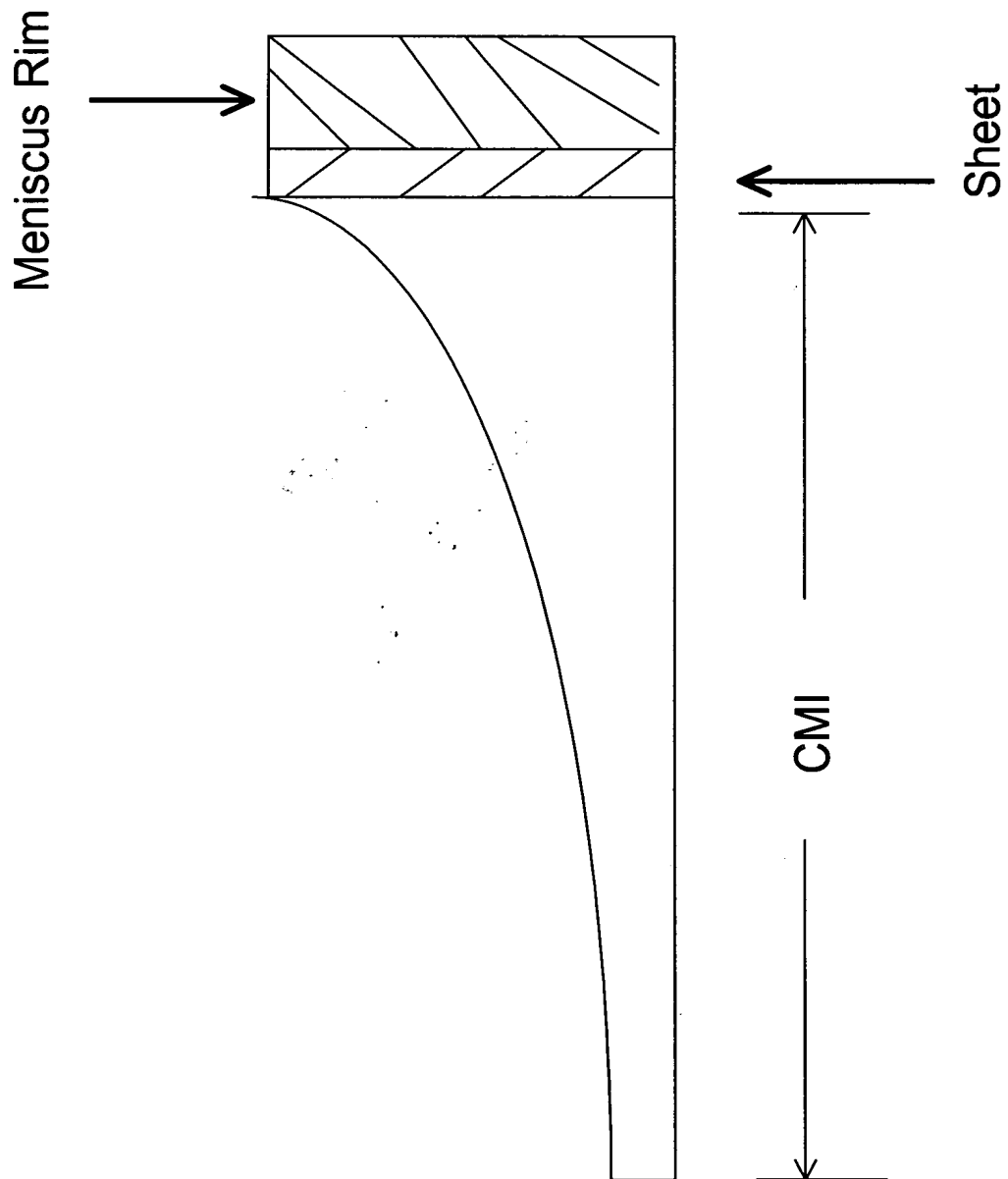

FIG. 8